Histopathological Alterations in some Tissues of *Heteroclarias* Juveniles Exposed to Lethal and Sub-lethal Concentrations of Chlorpyrifos and Ameliorative Potentials of Vitamin E to the Toxicity of the Pesticide

*Abdulkareem S.I., M.O. Ajetunmobi and Y.O. Yekini

Department of Zoology, University of Ilorin, Ilorin, Nigeria. *Corresponding author's e-mail: *iyabodesaratu@yahoo.com; abdulkareem.si@unilorin.edu.ng*

Abstract

The use of pesticides on farmlands to reduce pest and increase crop yields could have detrimental effect on fish when eroded into water bodies. Histopathological effect of lethal and sub-lethal concentrations of Chlorpyrifos (CPF) on Heteroclarias juveniles (Heterobranchus and Clarias) and the ameliorative potentials of vitamin E to the pesticide was investigated. Juveniles of Heteroclarias were assessed in a static renewal bioassay for the period of 96 h, the fish were exposed to various concentrations (0.0 ppm, 1.0 ppm, 2.0 ppm, 3.0 ppm, 4.0 ppm and 5.0 ppm), 0.24 ppm for 28 days and fed on varying concentrations (50 mg, 250 mg, 500 mg and 1000 mg) of vitamin E per kg of diet. The 96 hours LC_{50} values were calculated to be 2.4 ppm. During the experiments, uncoordinated behaviours such as erratic swimming and sudden quick movements were observed. At the end of the experiments, the fish were sacrificed, with the gills and liver obtained for histopathological assay. The result revealed varying types of alterations, like disruption of cartilaginous core, ruptured epithelia, epithelia necrosis, aneurysm, cellular degeneration, lamella degeneration, lamella fusion and hyperplasia in the gills of the exposed fish compared to control, while nuclear alterations, nuclear vacuolation, sinusoidal disruption, fatty degeneration, focal fibrosis and necrosis were recorded in the liver of CPF-exposed fish compared to control. However, the severity of damage reduced as the concentration of vitamin E in the diet increased except in the group fed on the highest concentration of vitamin E. The result of this study indicated that both acute and chronic concentrations of Chlorpyrifos caused various pathological alterations in Heteroclarias juveniles, but, vitamin E is capable of neutralizing the toxic effect of Chlorpyrifos and reduce the pathological lesions in Heteroclarias juveniles.

Keywords: Lethal, Sub-lethal, Chlorpyrifos, Histopathology, Heteroclarias, Vitamin E

Introduction

Increased human population growth and advances in agricultural practices in the use of modern chemicals have caused great decline in fish population. Among the chemical pollutants that contaminate water bodies are pesticides, the use of pesticides in the control of pests that attack food crops has tremendously reduced cost, improved the quality and quantity of food products. However, continuous use of these pesticides could pose potential health hazards on aquatic organisms, particularly fish, when the residues of the pesticides are eroded or leached into the water bodies through runoff during rainfall, which may in turns have adverse effect on man through food chain. Ability of pesticides to persist in the environment and accumulate in the organs of fish could cause pathological alterations in these organs that may eventually cause stress and fish death (Arcury *et al.*, 2007). Fish constitute one of the major sources of animal protein that contribute to a nation's economy through foreign exchange and employment (FAO, 2000). Among the

Tanzania Journal of Agricultural Sciences (2020) Vol. 19 No. 2, 67-77

commonly used pesticides is Chlorpyrifos (CPF)(O,O-diethyl-O-3,5,6-trichlor-2pyridyl phosphorothioate), a broad spectrum organophosphate insecticide in the control of home pests and sub-terrestrial insects such as termites that affect agricultural crops (Rao *et al.*, 2005) and Fountain *et al.*, 2007).

The osmoregulatory and excretory roles of both the gills and the liver exposed them to adverse effect of toxicants in water (Camargo and Martinez, 2007). Several reports have been documented on the effects of different organophosphate pesticides on the tissues of different fish species, such as effect of Chlorpyrifos on guppies (Poecilia reticulata) (De Silva and Samayawardhena, 2002); Oreochromis mossambicus (Kunjamma et al., 2008); Oreochromis niloticus (Kunjamma, 2008); Channa punctatus (Devi and Mishra. 2013); Channa punctatus (Raibeemol and Chitra, 2015); monocrotophos on Anabas testudineus (Santhakumar et al., 2001); methyl parathion on Corydoras paleatus (Fanta et al., 2003); deltamethrin on Gambusia affinis (Cengiz and Unlu, 2006) and dichlorvos on Cirrhinus mrigala (Velmurugan et al., 2009). Among these research works, information on the toxicity effect of Chlorpyrifos on Heteroclarias and ameliorative potential of vitamin E is sparse. Vitamin E is a fat-soluble organic compound that has antioxidant effect (Brigelius-Flohe and Traber, 1999). It helps to stop the production of reactive oxygen species (ROS) by donating hydrogen atom to a free radical (Packer, et al., 2001 and Traber and Stevens, 2011). The use of vitamin E as an ameliorative agent has been carried out by many researchers (Isa et al., 2011, Ibrahim and Banaee, 2014 and Olsvik et al., 2015), but none of these has used Heteroclarias as test organism. There is therefore the need to investigate the ameliorative potentials of vitamin E on this fish. This research work estimated the ameliorative potentials of vitamin E on Heteroclarias exposed to Chlorpyrifos.

Materials and Methods Experiment set up

Juveniles of *Heteroclarias* with average weight 21.4 ± 1.3 g and average length 11.12 ± 0.8 cm were purchased from TJ Farm Ogidi,

Ilorin, Kwara State, Nigeria. The fish were transported in a well aerated plastic container to the laboratory of the Department of Zoology University of Ilorin, Kwara State, Nigeria. They were left unfed throughout the day so as to avoid mortality that may result from indigestion as a result of stress. The fish were kept in large bowls of 40 litre capacity and were acclimatized for 14 days under a temperature of 24-25°C. During this period, they were fed twice daily with commercial feeds (Durante-35% crude protein) at 4% body weight (Meyer et al., 1993) and water was changed every two days to prevent pollution (FAO, 1986). The fish were observed for behavioural changes (USEPA, 1996). Feeding was suspended 24 h before the commencement of the experiment (USEPA, 1996). The pesticide used was purchased from a commercial agrochemical store in Ilorin, Kwara State It is a chemical formulation of O, O-diethyl-O-3,5,6trichlor-2-pyridyl phosphorothioate and is also known as Dursban or Lorsban.

Range finding test

Range finding test (Abdulkareem *et al.* 2019) was carried out to determine the concentration of chlorpyrifos to be used during the acute toxicity test. This test was carried out by dissolving varying concentrations of chlorpyrifos in 100 ml of distilled water to form the stock solution and monitored for 24 hours to determine concentration of toxicant to be used for the experiment.

Acute toxicity test

Acute static toxicity tests were carried out according to USEPA, (1996). Based on the results from the range finding test, two (2 ml) of Chlorpyrifos was introduced into 100 ml distilled water and mixed thoroughly to make the stock solution from which varying concentrations of 1.0 ppm, 2.0 ppm, 3.0 ppm, 4.0 ppm and 5.0 ppm each were measured into into10 litres of water in plastic aquarium with ten fish each in each concentration. The fish were not fed 24 h before the experiment and during the experiment (USEPA, 1996). The experiment lasted for 96 hours and a constant renewal method was used to maintain the concentration of the toxicant during the test period. The fish behaviour and mortalities with the physicochemical parameters were also observed in the test accordingly. Fish were considered dead when the opercula movement ceased and they stopped responding to gentle poking. Lethal concentration at which 50% of the *Heteroclarias* juveniles die (LC₅₀) was calculated after 96 hours of exposure using Arithmetic method of Kaber (Dede, 1992, using Arithmetic method of kaber for calculating LC₅₀ (adopted by Dede 1992),

$$\sum Lc_{50} = L_{c100} - \frac{\sum mean \ death X concentration \ difference}{Number \ of \ fish \ per \ group}$$

Ameliorative experiment (chronic)

Ameliorative experiment was carried out by exposing the fish to sub-lethal concentrations of Chlorpyrifos for 28 days based on the LC_{50} (2.40 ppm) value obtained in the acute toxicity test. The fish were selected randomly and distributed into six groups (A,B,C,D,E&F) of ten fish each in plastic aquaria containing chlorine-free borehole water. The fish exposed to 0.24 ppm (1/10 LC₅₀ of Chlorpyrifos) for 28 days (Narra et al., 2011) and the experiment was carried out in triplicate (Pathirantine and Athauda 1999). Group A served as the control and was fed on basal diet without toxicant; Group B was exposed to 0.24 ppm Chlorpyrifos and fed on basal diet; while group C was exposed to 0.24 ppm Chlorpyrifos and fed on 50 mg vitamin E/kg of diet; and group D was exposed to 0.24 ppm Chlorpyrifos and fed on 250 mg of vitamin E/kg of diet. The other two groups E & F were exposed to 0.24 ppm chlorpyrifos and fed on 500 mg & 1000 mg of vitamin E/kg of diet respectively. Renewal of corresponding concentration was done every day with freshly prepared chlorpyrifos to maintain the Chlorpyrifos concentration (Vutukuru, 2007). During the chronic phase, the fish were fed twice daily (9:00 a.m. and 4:00 p.m.) on basal diets formulated with fish meal (30%), soya bean (20%), maize corn (30%), groundnut cake (18%), bone meal (0.4%), methionine (0.4%), lysine (0.4%), vitamin C (0.2%), salt (0.2%), premix (0.2%) which formed 100% balanced diet. The diets were supplemented with graded levels (0, 50, 250, 500 and 1000 mg) of vitamin $E kg^{-1}$ and fed to six groups of ten (10) fish each

for 28 days. After the experimental period, five fish were randomly picked and sacrificed for histopathological analysis.

Water quality parameters

Some water quality parameters such as: pH, temperature and dissolved oxygen (DO) were measured by the use of PH meter, thermometer DO meter respectively Standard procedure in the methods describe by the American Public Health Association (APHA, 1995).

Histopathological assay

At the end of the exposure periods, the fish were sacrificed to remove gills and liver for histological examination. The tissues were placed in 10% formalin to prevent autolytic and bacterial spoilage. The fixed tissues were dehydrated in alcohol and dealcoholized with clearing agent, embedded in molten paraffin wax (56-58°C) and sectioned at 7 µm using a microtome. The sections were oven-dried and stained with haematoxylin and eosin. Stained tissues were dehydrated, rinsed to remove excess stain and allowed to dry, after which microscopic examination was carried out and photomicrographs were taken through photographic attachment to **OLYMPUS** microscope (Hinto et al., 1992).

Results

Behavioural responses

The various abnormal behaviours observed in the exposed fish included erratic swimming, air-gasping attitude (respiratory distress), leaning behaviour and mucus discharge. Exposed fish showed morphological and behavioural alterations with varying concentrations of Chlorpyrifos before death. These changes include white coloration of fins, slow response to touch, lateral bending of the body, erratic and spiral swimming, sudden quick movement, body colour change and swollen abdomen. Extent of damage increases with increase in concentrations of pesticide. The percentage mortality increases with increase in concentration of Chlorpyrifos. Highest percentage mortality (100%) was recorded at 5.0 ppm while the lowest per cent mortality (10%) was recorded at 1.0 ppm. The lethal concentration of Chlorpyrifos that caused 50% mortality in *Heteroclarias* juveniles wasepithelia and disruption of cartilaginous core2.4 ppm (Table 1).(Fig. 3 a-f) here was no alteration in the liver of

		50/	1.		
Concentration (ppm)	Concentration difference	\sum Real & replicate mean alive	∑ Real & replicate mean death	Mean death	Mean death x concentration difference
0.00	1	10	0	0	0
1.00	1	9	1	1	1
2.00	1	8	2	2	2
3.00	1	4	6	6	6
4.00	1	3	7	7	7
5.00	1	0	10	10	10

Table 1: Lethal concentration (LC₅₀) value of chlorpyrifos on *Heteroclarias* for 96 hr

$$L_{c50} = 5.0 - \frac{26.0}{10}$$

 $Lc_{50}=2.4$ ppm

Histopathological alteration

The gills of fish in the control group recorded normal cellular orientation, while the gills of the groups exposed to different concentrations of chlorpyrifos for 96 h showed general cellular disorientation such as lamellar fusion, oedema and degenerative gill filament, disruption of cartilaginous core, aneurysm, lamellar disorganization and necrosis (Fig. 1a-e). Several histopathological alterations were also recorded in the liver of *Heteroclarias* exposed to different concentrations of chlorpyrifos after 96 h were cytoplasmic degeneration, Fatty degeneration, sinusoidal distortion, focal fibrosis and necrosis compared to the control group with normal cellular structure (Fig. 2a-e).

At the end of 28 days of amelioration, the gills of the fish exposed to chlorpyrifos without ameliorative agents showed various types of pathological lesions like epithelial necrosis, cellular degeneration, disruption of cartilaginous core and ruptured epithelial. However, some histopathological alterations were also recorded in the groups of fish ameliorated with varying concentrations of vitamin E, but, the severity of damage decreased as the concentrations of vitamin E increased, except in the group ameliorated with the highest concentration of vitamin E with severe damages such as ruptured

the control group fed on basal feed only without toxicant, but the liver of the group exposed to chlorpyrifos without amelioration recorded different types of alterations, among which are nuclear alteration, sinusoidal disruption , fatty degeneration and focal fibrosis. However, the severity of alterations reduced as the concentrations of vitamin E in the diet increased except in group F that were fed on the highest concentration of vitamin E with epithelial necrosis which is a severe damage (Fig. 4 a-f).

Discussion

The abnormal behaviours such as slow response to touch, lateral bending of the body, gasping for air, erratic and spiral swimming and sudden quick movement observed in this experiment could be a response to the toxic effect of Chlorpyrifos. This was similar to the observations of Ali and Kumar, (2012) and Jindal and Kaur (2014) who exposed Channa punctatus and Ctenopharyngodon idellus to Chlorpyrifos respectively. Gasping for air at the surface of water could be attributed to oxygen depletion as a result of oxidative stress induced by the toxicant (Katja et al., 2005). The abnormal behaviour such as hyperactivity exhibited by the Chlorpyrifos-exposed fish might be attributed to accumulation of acetylcholine in synaptic and neuromuscular junctions of the fish as a result of inhibition of hydrolysis of acetylcholine by enzyme acetylcholinesterase induced by toxic effect of the toxicant (Rao et al. 2005)



(e)

Figure 1: Photomicrograph of gills of *Heteroclaria* exposed to chlopyrifos for 96 hours (H&E x100)

- (a) Gills of Heteroclarias in the control group show normal morphology with normal primary and secondary lamellae and hyperplasia (HP);
- (b) Lamellar fusion (LF), oedema (O) and degenerative gill filament (DGF) in the gills of *Heteroclarias* exposed to 1.0 ppm chlopyrifos;
- (c) Disruption of cartilegenous core (DCC), degenerative gill filament (DGF) and necrosis (N) in the gill of *Heteroclarias* exposed to 2.0 ppm chlopyrifos;
- (d) Cellular degeneration (CD) and disruption of cartilegenous core (DCC) in the gill of *Heteroclarias* exposed to 3.0 ppm chlopyrifos and
- (e) Lamellar disorganization (LD), necrosis (N), oedema (O) and aneurysm (A) in the gill of *Heteroclarias* exposed to 4.0 ppm chlorpyrifos

and Lakshmaiah, 2016). The increased mucus secretion observed in the Chlorpyrifos-exposed fish was a sign of the inflammatory reaction in response to the toxic effect of the toxicant (Rao, 2006 and Adekunle, 2015). The 96 h LC_{50} value of 2.4 ppm recorded in this study was in contrast with the report of Oruc, (2010) who recorded 98.67µgL as the 96 h LC_{50} values of Chlorpyrifos in juveniles of *Oreochromis niloticus*. Various histopathological lesions recorded in the gills

of Heteroclarias exposed to Chlorpyrifos could probably be attributed to the oxidative stress induced by Chlorpyrifos, gill being an organ of excretion, respiration and osmoregulation. Hyperplasia shown in the control gill could be due to the stress incurred during the course of the experiment or as a result of protective and defensive mechanism. This was in accordance with the reports of Kunjamma *et al.* (2008) in the gills of *Oreochromis mossambicus* exposed

Tanzania Journal of Agricultural Sciences (2020) Vol. 19 No. 2, 67-77

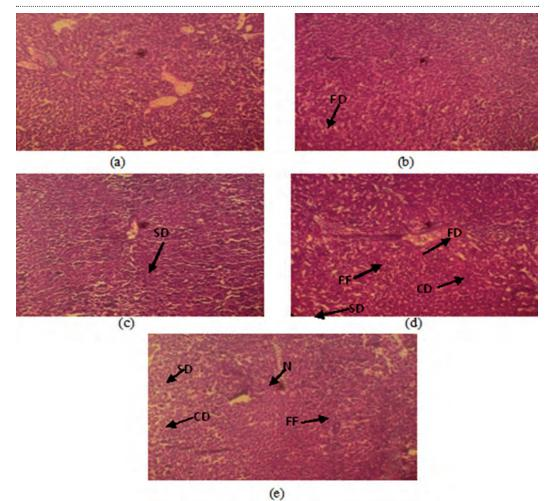

Figure 2: Photomicrograph of liver of Heteroclarias exposed to chlorpyrifos for 96 hours (H&E x100)

- (a) Liver of *Heteroclarias* in the control group showed normal hepatocytes;
- (b) Fatty degeneration (FD) in the liver of *Heteroclarias* exposed to 1.0 ppm chlorpyrifos;
- (c) Sinusoidal distortion in the liver of *Heteroclarias* exposed to 2.0 ppm chlorpyrifos;
- (d) Cytoplasmic degeneration (CD), fatty degeneration (FD), sinusoidal distortion (SD) and focal fibrosis (FF) in the liver of Heteroclarias exposed to 3.0 ppm chlorpyrifos and
- (e) Sinusoidal distortion (SD), focal fibrosis (FF), cytoplasmic degeneration (CD) and necrosis (N) in the liver of *Heteroclarias* exposed to 4.0 ppm chlorpyrifos.

to Chlorpyrifos, and Velmurugan *et al.* (2009) in the gills of *Cirrhinus mrigala* exposed to Dichlorvos. Lamella fusion, aneurysm, lamella disorganization and cellular degeneration observed in the Chlorpyrifos-exposed fish could be due to damage of the secondary lamellae that lead to rupture of the blood vessels as a result of toxic effect of Chlorpyrifos. This was in agreement with the reports of Jiraungkoorskul *et al.* (2002) in *Oreochromis niloticus* exposed to glyphosate, Lawrence *et al.* (2010) in *Clarias*

gariepinus exposed to Gammalin 20 and Devi and Mishra (2013) in the gills of *Channa punctatus* exposed to Chlorpyrifos. Epithelial necrosis observed in the chlorpyrifos-exposed fish could probably be due to damage of the cellular membrane as a result of depletion of oxygen across the gill filaments. This was in accordance with the reports of Juan *et al.* (2003) and Kunjamma, (2008) in the gills of *Oreochromis niloticus* exposed to Chlorpyrifos. Several hepatic damages recorded in the

An International Journal of Basic and Applied Research

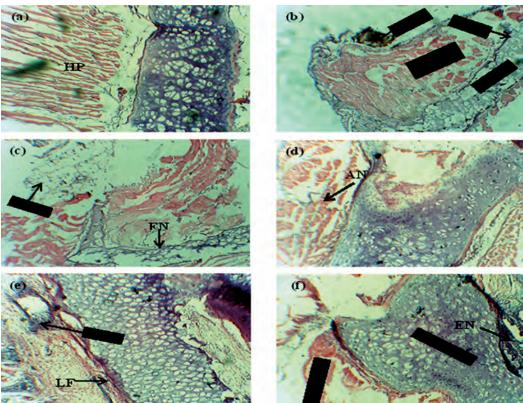

Figure 3(a-f): Photomicrographs of gills of *Heteroclarias* exposed to sub-lethal concentrations of chlorpyrifos and ameliorated with varying concentrations of vitamin E. (H&E.x100)

- (a) Gills of control fish fed on basal diet without toxicant show hyperplasia (HP);
- (b) Epithelia necrosis (EN), cellular degeneration (CD), disruption of cartilaginous core (DCC) and ruptured epithelia (RE) in the gills of fish exposed to chlorpyrifos and fed on basal diet;
- (c) Lamella degeneration (LD) and Epithelia necrosis (EN) in the gills of chlorpyrifos-exposed fish fed on 50 mg vitamin E/kg of diet;
- (d) Aneurysm (AN) in the gill tissue of chlorpyrifos-exposed fish fed on 250 mg of vitamin E/kg of diet;
- (e) Aneurysm (AN) and lamellar fusion (LF) in chlorpyrifos-exposed fish fed on 500 mg of vitamin E/kg of diet and
- (f) Disruption of cartilaginous core (DCC), ruptured epithelia (RE) and Epithelia necrosis (EN) in chlorpyrifos-exposed fish fed on 1000 mg of vitamin E/kg of diet.

liver of *Heteroclarias* juveniles exposed to Chlorpyrifos could be attributed to the roles played as a detoxification organ (Dutta *et al.*, 1993). Histopathological alterations such as cytoplasmic degeneration, fatty degeneration and sinusoidal distortion observed in the liver of Chlorpyrifos-exposed fish could be as a result of accumulation of the toxicant through consumption of Chlorpyrifos contaminated feed. These alterations recorded agreed with the reports of Nassr-Allah (2007) in *Oreochromis niloticus* exposed to phenol, (Devi and Mishra, 2013) in *Channa punctatus*, Raibeemol and Chitra (2015) in the liver of *Etroplus maculatus* exposed to Chlorpyrifos; Ahmadivand *et al.*, (2014) in *Oncorhunchus mykiss* exposed to butchalor. Nuclear alteration, vacuolation and focal fibrosis recorded in this work was similar to the reports of Fanta *et al.*, (2003) in *Corydoras paleatus* exposed to methyl parathion, Cengiz and Unlu (2006) in *Gambusia affinis* exposed to deltamethrin and Velmurugan *et al.*, (2009) in *Cirrhinus mrigala* exposed to Dichlorvos. Reduction in the severity of damage recorded in both the gills and the liver of the groups of fish ameliorated with vitamin E was an indication that vitamin E is capable of playing the role of antioxidant to neutralize the toxic

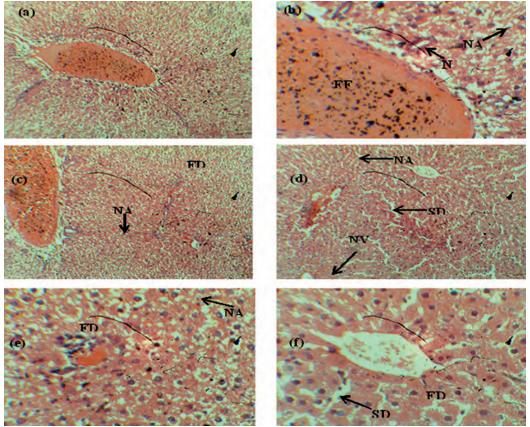

Figure 4 (a-f): Photomicrographs of liver of Heteroclarias exposed to sub-lethal concentrations of chlorpyrifos and fed on varying concentrations of vitamin E for 28 days (H&E 100)

- (a) Liver of fish fed on basal diet without toxicant;
- (b) Focal fibrosis (FF), necrosis (N) and nuclear alteration (NA) in the liver of chlorpyrifos-exposed fish fed on basal diet;
- (c) Fatty degeneration (FD) and nuclear alteration (NA) in the liver of chlorpyrifos-exposed fish fed on 50 mg of vitamin E/kg of diet;
- Sinusoidal distortion (SD), nuclear vacuolation (NV) and nuclear alteration (NA) in the liver of chlorpyrifos-exposed (d) fish fed on 250 mg of vitamin E/kg of diet;
- Fatty degeneration (FD) and nuclear alteration (NA) in the liver of chlorpyrifos-exposed fish fed on 500 mg of vitamin (e) E/kg of diet and
- Fatty degeneration and sinusoidal distortion in the liver of chlorpyrifos-exposed fish fed on 1000 mg of vitamin E/kg (f) of diet.

effect induced by Chlorpyrifos in Heteroclarias Conclusion juveniles. Reduction in micronucleus induction and percentage frequencies were also reported in Heteroclarias exposed to Chlorpyrifos and fed on feed that was supplemented with Vitamin E (Abdulkareem et al., 2019). Also, the reduction in the pathological lesions recorded in the gills and liver of these fish were similar to those reported in the gills and liver of Clarias gariepinus ameliorated with Ackee Apple (Blighia sapida) (Iyiola et al., 2018).

This study revealed that chlorpyrifos induced oxidative stress which induced various pathological lesions in the gills and liver of Heteroclarias in both the acute and chronic exposure. The mild alterations recorded in vitamin E-fed fish, implies that vitamin E is capable of ameliorating the toxic effect of Chlorpyrifos in Heteroclarias juveniles.

References

Abdulkareem S.I., Anifowose A.T., Y. Tijani and Awolola T.K. (2018). Toxicolgical impact

Histopathological Alterations in some Tissues of *Heteroclarias* Juveniles 75

of chlorpyrifos and ameliorative potentials of vitamin E on nuclear abnormalities in erythrocytes of *Heteroclarias*. Tropical Freshwater Biology, 28(1) (2019) 89-104.

- Adekunle, D.M. (2015). Toxicity of the herbicide glyphosate (Round up) on fingerlings of *Heteroclarias* (Hybrid) (Master's thesis). Ahmadu Bello University, Zaria.
- Ahmadivand, S., Farahmand, H., Mirvaghefi, A., and Eagderi, S., (2014). Histopathological and hematological response of male rainbow trout (*Oncorhynchus mykiss*) subjected to butachlor. Veterinarni medicina, 59:43-439.
- Ali, D. and Kumar, S. (2012). Study on the effect of chlorpyrifos on acetylcholinesterase and haematological response in freshwater fish Channa punctatus (Bloch). The IIOAB Journal, 3(5):12-18.
- APHA (American Public Health Association)
 American water works Association and
 Water pollution control federation (1995).
 Standard methods for Examination of
 Water and waste water, 19th Edn. American
 public Health Association Washington D.C.
- Arcury, T.A., Grzywacz, J.G., Barr, D.B., Tapia, J., Chen, H. and Quandt, S.A. (2007). Pesticide urinary metabolite levels of children in eastern North Carolina farm worker households. Environ Health Perspect, 115: 1254–1260.
- Brigelius-Flohé, R., Traber, M.G. (1999). Vitamin E: function and metabolism. FASEB J., 13(10): 1145–1155.
- Camargo, M.M. and Martinez, C.B. (2007). Histopathology of gills, kidney and liver of a Neotropical fish caged in an urban stream. Neotropical Ichthyology, 5: 327-336.
- Cengiz, E.I. and Unlu, E. (2006). Sublethal effects of commercial deltamethrin on the structure of the gill, liver and gut tissues of mosquitofish, Gambusia affinis: A microscopic study. Environmental Toxicology Pharmacology, 21: 246–253.
- Dede, E.B., (1992). Determination of LD_{50} of metakelfn in rats. Journal of science, 111(1): 1-7
- De Silva, P.M. and Samayawardhena, L.A. (2002). Low concentrations of lorsban in water result in far reaching behavioral and histological effects in early stages in guppy.

Ecotoxicol. Environ. Saf., 53: 248-254.

- Devi, Y. and Mishra, A. (2013). Histopathological alterations in gill and liver anotomy of freshwater, air breathing fish Channa Punctatus after pesticide hilban® (Chlorpyrifos) treatment. Advances in Bioresearch, 14(2) 57-62.
- Dutta, H.M., Adhikari, N.K., Singh, P.K. and Munghi, J.S., (1993). Histopathological changes induced by malathion in the liver of a freshwater catfish, Heteropneutes fossilis (Bloch). Bulletin of Environmental Contamination and Toxicology, 51: 895-900.
- Fanta, E., Rios, F.S., Romao, S., Vianna, A.C.C. and Freiberger, S. (2003). Histopathology of the fish Corydoras paleatus contaminated with sublethal levels of organophosphorus in water and food. Ecotoxicology and Environmental Safety, 54: 119-130.
- FAO (1986). Irrigation Water Management: Irrigation Water Needs. Training manual no. 3. Food and Agriculture Organization of the United Nations, Via delle Terme di Caracalla, 00100 Rome, Italy.
- FAO (2000). Manual of methods in aquatic environment research part 4. Basis for selecting biological test to evaluate marine pollution. FAO Fish Tech. Paper (104): 31pp
- Fountain, M.T., Brown, V.K., Cange, A.C., William, O.C.S. and Murray, P.J. (2007). The effects of the insecticide chlorpyrifos on spider and collembola communities. Pedobiologia, 51: 147-158 Hinto, D.E., Baumann, P.C., Gardner, G.R., Hawkins, W.E., Hendricks, J.D., Murchelano, R.A. and Okhiro, M.S. (1992): Histopatjolgical biomarkers. In: Huggett, R.J., Kimerle, R.A., Mehle, J.R. Bergman, H.L., (Eds), Biomarkers: Biochemical, Physiological and Histological Markers of Anthropogenic Stress, Lewis Publishers, Boca Raton pp. 155-209.
- Ibrahim, A.T.A and Banaee, M. (2014). Ameliorative effect of lycopene and vitamin E on some haematological and biochemical parameters of Oreochromis Niloticus against diazinon toxicity. Advances in Plants and Agriculture Research, 1(3): 14.

- Issa, A.M., Gawish, A.M. and Esmail, G.M. (2011). Histological hazards of chlorpyrifos usage on gills and kidneys of *Tilapia nilotica* and the role of vitamin E supplement in Egypt. Life Science Journal, 8(4): 113-123.
- Iyiolaa,, A.A. Adeagboa, W.S. Weliangeb, F. A. Sulaimonc, Abdulkareem, Abass T. Anifowoshe and Belewu (2018). Genotoxic and histopathological effects of chlorpyrifos on african catfish, *c. gariepinus* and ameliorative potentials of ackee apple, *blighia sapida* seed. available online at sjuoz.uoz.edu.krd 6(1), pp. 1–7, mar, 2018.
- Jindal, R. and Kaur, M. (2014). Acetylcholinesterase inhibition and assessment of its recovery response in some organs of Ctenopharyngodon idellus induced by chlorpyrifos. International Journal of Science, Environment and Technology, 3(2): 473 – 480.
- Jiraungkoorskul, W., Upatham, E.S., Kruatrachue, M., Sahaphong, S., VichasriGrams, S. and Pokethitiyook, P., (2002). Histopathological effects of Roundup, a glyphosate herbicide, on Nile tilapia (*Oreochromis niloticus*). Asia Journal of Science, 28: 121-127.
- Juan, B.O., Gonzalez, M.L. and Cameron, S. (2003). Histopathological changes induced by lindane in various organs of fishes. Scientia Marina, 67: 53-61.
- Katja, S., Georg, B.O.S., Stephan, P. and Christian, E.W.S. (2005). Impact of PCB mixture (Aroclor 1254) and TBT and a mixture of both on swimming behaviour, body growth and enzymatic biotransformation activities (GST) of young crap (Cyprinus carpio). Aquatic Toxicology, 71: 49-59.
- Kunjamma, A.K.P. (2008). Biochemical effects of the pesticide chlorpyrifos on the fish oreochromis mossambicus (Peters, 1852) (Doctoral dissertation). Cochin university of science and technology, Cochin.
- Kunjamma, A.K.P., Philip, B., Smitha, V.B. and Jisha, J. (2008). Histopathological effects on Oreochromis mossambicus (tilapia) exposed to chlorpyrifos. Journal of Environmental Research and Development, 2(4): 553-559.

- Lakshmaiah, G. (2016). Concentration related differences in the inhibition of acetylcholinesterase activity in the common carp Cyprinus carpio by phorate, an organophosphorous insecticide. International Journal of Advances in Scientific Research, 2(04): 083-088.
- Lawrence, E. and Temiotan, E., (2010). Histopathological effects of Gammalin 20 on Clarias gariepinus. Applied and Environmental Soil Science, 2010: 1-8.
- Meyer, A., Biermann C.H. and Orti G. (1993). The phylogenetic position of the zebra fish (Daniorerio), a model system in development biology: An invitation to the comparative method. Proceedings of the Royal Society, London, 252: 231-236.
- Narra Reddy Madhusudan, Ghousia Begum, Kodimyala Rajender, and Janapala Venkateswara Rao (2011). Toxic impact of two organophosphate insecticides on biochemical parameters of a food fish and assessment of recovery response. Toxicology and Industrial Health 28(4): 343-52•
- Nassr-Allah, H. (2007). Physiological and histopathological alterations induced by phenol exposure in Oreochromis aureus juveniles. Turkish Journal of Fisheries and Aquatic Sciences, 7: 131-138.
- Olsvik, P.A., Berntssen, M.H.G and Softeland, L. (2015). Modifying effects of vitamin on chlorpyrifos toxicity in Atlantic salmon. PLOS ONE, 10(3): 1-21.
- Oruç, E.O. (2010). Oxidative stress, steroid hormone concentrations and acetylcholinesterase activity in Oreochromis niloticus exposed to chlorpyrifos. Pesticide Biochemistry and Physiology 96: 160-166.
- Packer, L., Weber, S.U., Rimbach, G. (2001). Molecular aspects of alpha-tocotrienol antioxidant action and cell signalling. Journal of Nutrition, 131(2): 3698–738.
- Pathirantine, A. and Athauda, P. (1999). Toxicity of chlorpyrifos and dimethoate to fingerlings of Nile Tilapia, *Orechromis niloticus*. Journal of Aquatic Sciences, 3: 77-84.
- Raibeemol, K.P and Chitra, K.C. (2015). A study on median lethal concentration

Histopathological Alterations in some Tissues of *Heteroclarias* Juveniles 77

and behavioural responses of cichlid fish, Etroplus maculatus (Bloch, 1795) exposed to organophosphorus insecticide, chlorpyrifos. Global Journal for Research Analysis, 5:153.

- Rao, V., Parvati, J., K., Kavitha, P., Jakka, N.M. and Pallela, R. (2005). Effect of chlorpyrifos and monocrotophos on locomotor behaviour and acetylcholinesterase activity of subterranean termites, Odontotermes obesus. Pest. Manage. Sci, 61: 417–421.
- Rao, J.V., Begum, G., Jakka N.M., Srikanth, K. and Rao, R.N. (2006). Sublethal effects of profenofos on locomotor behavior and gill architecture of the mosquito fish, Gambusia affinis. Drug and Chemical Toxicology 29(3): 255-267.
- Santhakumar, M., Balaji, M., and Ramudu, K. (2001). Gill lesions in the perch, Anabas testudineus, exposed to monocrotophos. Journal of Environtal Biology, 22(2): 87-90.
- Traber M.G., Stevens J.F.; Stevens (2011). "Free Radical Biology and Medicine –

Vitamins C and E: Beneficial effects from a mechanistic perspective". Free Radical Biology and Medicine 51(5): 1000–13. doi:10.1016/j.freeradbiomed.2011.05.017. PMC 3156342. PMID 21664268.

- United States Environmental Protection Agency (USEPA) (1996). Ecological effects test guidelines. OPPTS 850. 4200 toxicity test. EPA 712-C-96-154. United States Environmental Protection Agency.
- Velmurugan, B., Selvanayagam, M., Cengiz, E.I. and Unlu, E. (2009). Histopathological changes in gill and liver tissues of freshwater fish Cirrhinus mrigalla exposed to dichlorvos. Brazillian Archives of Biology and Technology, 52: 1291-1296.
- Vutukuru S.S., Parabhath N.A., Avender M. B. and Anjaneywu Y. (2007). Effects of Arsenic and chromium on the serum Amino-Transferases Activity in Indian major carp, Labeo rohita. International Journal of Envionmental. Research Public Health, 4(3): 224-227.